



COCO PATH

399 Taylor Blvd., Suite 200
Pleasant Hill, CA 94523

Phone (925) 270-3575 Fax (925) 270-3589
www.cocopath.net

ORAL PATHOLOGY

CONTRA COSTA PATHOLOGY ASSOCIATES

Medical Director: Nader Shihabi, M.D.

Nicholas Byrne, M.D. Barry Latner, M.D.
Courtney Chapman, M.D. Risha Ramdall, M.D.
Esha Gollapalle, M.D. Abha Soni, D.O.
Dennis Hwang, M.D. Rebecca Spies, M.D.
Keith Lai, M.D. David Zlotnick, M.D.

PATIENT INFORMATION			
REQUIRED	Last Name	First Name	COLLECTION DATE
	Date of Birth	[] Male [] Female	ORDERING PHYSICIAN NAME (Last, First) PLEASE PRINT
	Address		
	City	State Zip	
	Home Number () ()	Work Number () ()	
BILLING		ATTACH BOTH SIDES OF ALL INSURANCE CARDS	
DIAGNOSIS		ICD10:	
		COPIES TO: NAME / FAX	
		COPIES TO: NAME / FAX	

X-ray Enclosed: Y N

- History of chief complaint
- Clinical/Operative findings.
- Tobacco use: Past Present



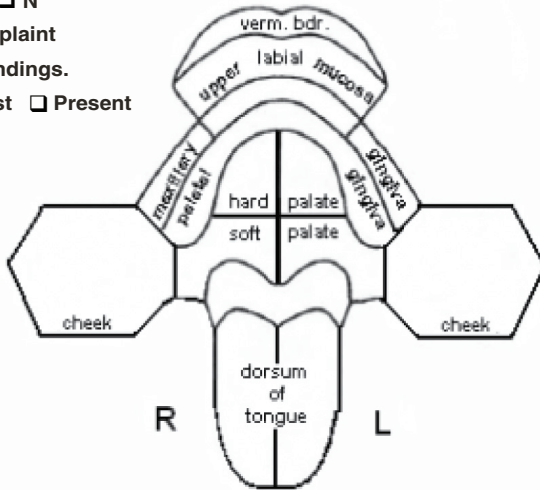

Indicate on the diagram below the exact site of the biopsy



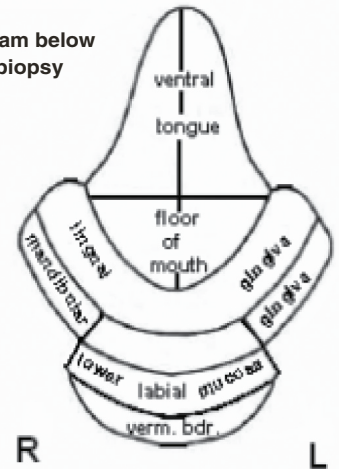

ORAL PATHOLOGY	
SOURCE OF TISSUE	CLINICAL INFORMATION/IMPRESSION
A.	
B.	
C.	
D.	
E.	
F.	